



Dynamic Imaging is Essential

- Planning & Seizing Thoracic / Abdominal Stentgrafts
- Prediction of Endoleaks and Dissections



Dynamic Imaging

Asymmetric aortic expansion of the aneurysm neck: Analysis and visualization of shape changes with electrocardiogram-gated magnetic resonance imaging

Joffrey van Prehn, MD,** Joost A. van Herwaarden, MD, PhD,* Koen L. Vincken, PhD,*
Hence J. M. Verhagen, MD, PhD,** Frans L. Moll, MD, PhD,* and Lambertus W. Bartels, PhD,*
Utrecht and Retterlam, The Netherlands

JOURNAL OF VASCULAR SURGERY June 2009



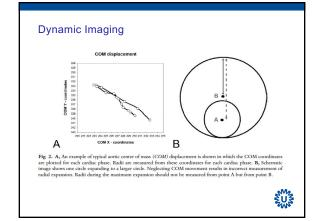

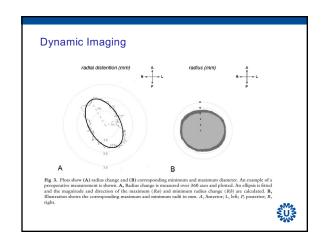

Dynamic Imaging | Page | 1807 | 1807 | 1807 | 1807 | 1807 | 1807 | 1807 | 1807 | 1807 | 1807 | 1807 | 1807 | 1807 | 1807 | 1807 | 1807 | 1807 | 1807 | 1807 | 1807 | 1807 | 1807 | 1807 | 1807 | 1807 | 1807 | 1807 | 1807 | 1807 | 1807 | 1807 | 1807 | 1807 | 1807 | 1807 | 1807 | 1807 | 1807 | 1807 | 1807 | 1807 | 1807 | 1807 | 1807 | 1807 | 1807 | 1807 | 1807 | 1807 | 1807 | 1807 | 1807 | 1807 | 1807 | 1807 | 1807 | 1807 | 1807 | 1807 | 1807 | 1807 | 1807 | 1807 | 1807 | 1807 | 1807 | 1807 | 1807 | 1807 | 1807 | 1807 | 1807 | 1807 | 1807 | 1807 | 1807 | 1807 | 1807 | 1807 | 1807 | 1807 | 1807 | 1807 | 1807 | 1807 | 1807 | 1807 | 1807 | 1807 | 1807 | 1807 | 1807 | 1807 | 1807 | 1807 | 1807 | 1807 | 1807 | 1807 | 1807 | 1807 | 1807 | 1807 | 1807 | 1807 | 1807 | 1807 | 1807 | 1807 | 1807 | 1807 | 1807 | 1807 | 1807 | 1807 | 1807 | 1807 | 1807 | 1807 | 1807 | 1807 | 1807 | 1807 | 1807 | 1807 | 1807 | 1807 | 1807 | 1807 | 1807 | 1807 | 1807 | 1807 | 1807 | 1807 | 1807 | 1807 | 1807 | 1807 | 1807 | 1807 | 1807 | 1807 | 1807 | 1807 | 1807 | 1807 | 1807 | 1807 | 1807 | 1807 | 1807 | 1807 | 1807 | 1807 | 1807 | 1807 | 1807 | 1807 | 1807 | 1807 | 1807 | 1807 | 1807 | 1807 | 1807 | 1807 | 1807 | 1807 | 1807 | 1807 | 1807 | 1807 | 1807 | 1807 | 1807 | 1807 | 1807 | 1807 | 1807 | 1807 | 1807 | 1807 | 1807 | 1807 | 1807 | 1807 | 1807 | 1807 | 1807 | 1807 | 1807 | 1807 | 1807 | 1807 | 1807 | 1807 | 1807 | 1807 | 1807 | 1807 | 1807 | 1807 | 1807 | 1807 | 1807 | 1807 | 1807 | 1807 | 1807 | 1807 | 1807 | 1807 | 1807 | 1807 | 1807 | 1807 | 1807 | 1807 | 1807 | 1807 | 1807 | 1807 | 1807 | 1807 | 1807 | 1807 | 1807 | 1807 | 1807 | 1807 | 1807 | 1807 | 1807 | 1807 | 1807 | 1807 | 1807 | 1807 | 1807 | 1807 | 1807 | 1807 | 1807 | 1807 | 1807 | 1807 | 1807 | 1807 | 1807 | 1807 | 1807 | 1807 | 1807 | 1807 | 1807 | 1807 | 1807 | 1807 | 1807 | 1807 | 1807 | 1807 | 1807 | 1807 | 1807 | 1807 | 1807 | 1807 | 1807 | 1807 | 1807 | 1807 | 1807 | 1807 | 1807 | 1807 | 1807 | 1807 | 1807 | 1807 | 1807 | 1807 | 1807 | 1807 | 1807 | 1807 | 1807 | 1807

Value of ECG-gated CTA in EVAR & FEVAR

- Changes in Extensibility & Distensibility of the Aorta
- Changes in Neck-angulations over the Cardiac Cycle are of utmost importance to enhance short- and longterm outcomes of EVAR and FEVAR



Image Acquisition

- Contrast enhanced CT angiography most widely employed technique for imaging of TBAD ^{1,2}
- New generation CTs have sensitivities up to 100% and specificities 98-99% $^{\rm 3}$
- A 64-slice multidetector CT is used with a slice thickness of 0.625 mm ⁴

*Di Cesare E, et al. CT and MR imaging of the thoracic aorta. Open Med. 2016

*Valente T, et al. MDCT evaluation of acute aortic syndrame. Br ! Radiol. 2016

*Chiu KW, et al. Acute aortic syndrame: CT findings. Clin Radiol. 2013

*Ope-Li Zhao, et al. Multislike: spiral CT angiography for evaluation of acute aortic syndrame Echacardiagraphy 2017



Pitfalls CT for TBAD

- Aortic movement induces motion artefacts that can be misinterpreted as double lamina or intimal flaps¹
- If aortic dissection is suspected, ECG-gating should be used to prevent misinterpretation
 - > ECG gating synchronizes the CT scan and the cardiac cycle

 1 Meier C, et al. Pitfalls in suspected acute aortic syndrome. Case Rep Emerg Med 2015



Non-Gated

ECG-Gated

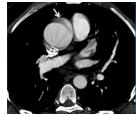

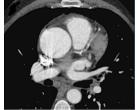

Image from: Valente T, et al. MDCT evaluation of acute aortic syndrome. Br J Radiol. 2



Which patients?

- · Dynamic information is useful in all patients
 - Blood pressure at the time of scanning
 - <u>Routine</u> ECG gated scans
- Prediction of dissection risk factors using dynamic information is important and applicable in patients connective tissue disease



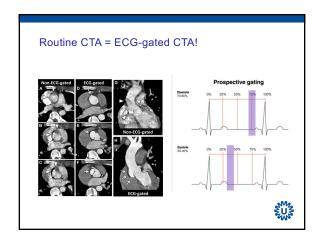

Routine CTA = ECG-gated CTA!

The upsides:

- Accurate imaging
- Information on cardiac cycle
- Software already available on every CT scanner
- No extra costs
- No extra radiation, especially not when prospectively gated
- Only takes one minute to attach the ECG-leads

There are no downsides!

It is already available, all centers should use it

