



Exposure of the Distal Internal Carotid Artery

Indications
Pre-op imaging
Positioning of the patient
Incision
Exposure

-Atherosclerosis
-Head and Neck Cancer
-Carotid body tumor
-Aneurysmal disease

Pre-operative Evaluation

• Duplex ultrasound

• Computed tomographic angiography

—Carotids

—COW

• Balloon occlusion test

• ENT evaluation

—Above mid-C2

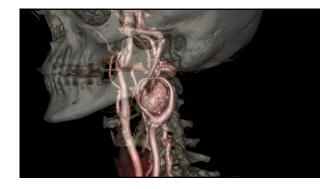

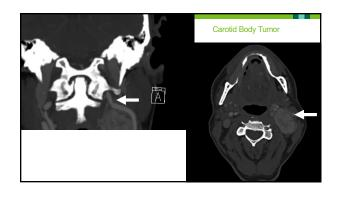

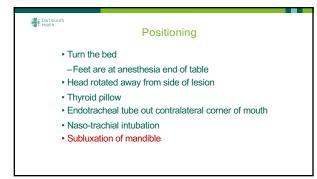

Incision

Lesion below C2

-Anterior border SCM extending posterior to ear

-Divide digastric muscle

Lesion above C2

-Extending anterior to ear

-Partial parotid resection (ENT)

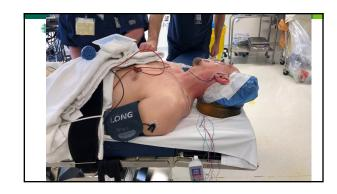

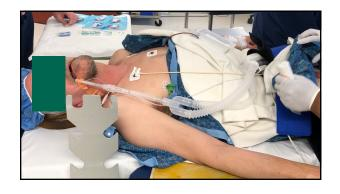

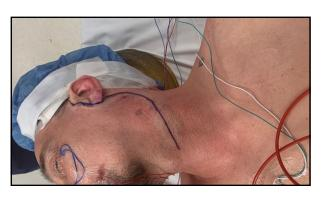



Exposure

- Superficial parotidectomy with facial nerve exposure
- Divide occipital branch of ECA mobilize hypoglossal nerve
- Divide digastric muscle
- Keep dissection localized to adventitia of ICA

































