Shape Memory Polymer Embolization Devices To Treat Gutter Endoleaks After Parallel Grafts: Technique And Results

James F. Mckinsey M.D., DFSVS, FACS

Mount Sinai Professor in Vascular Surgery and Interventional Radiology Systems Chief of Aortic Intervention for Mount Sinai Health Care System Surgical Director of the Jacobson's Aortic Center epartment of Surgery cahn School of Medicine at Mount Sinai



Disclosure:

WL Gore - Consultant

Terumo Aortic-SAB for Fenestrated Aortic Grafting and Educational Consultant

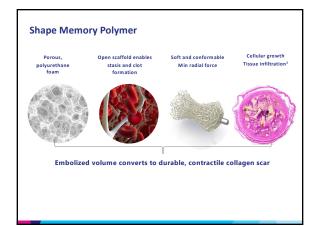

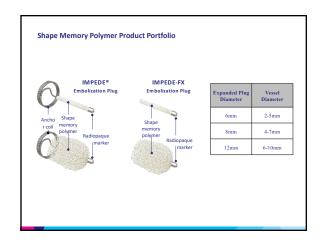

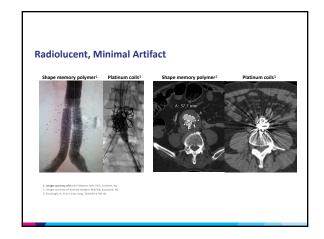

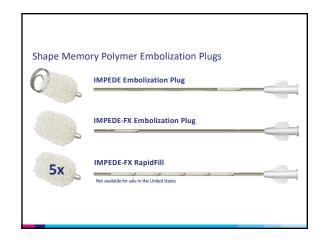

Н&Р

- ▶ 78 yo female with CAD and COPD
- ▶ 9 cm AAA
- ▶ 4 Vessel Thoracoabdominal repair 1 year prior
- ► Endoleak noted on CTA
- ▶ Possible Type 1A
- ► Could not find Type 1 on Angiogram

Transgraft Access
- 6F steerable Sheath
- 2mm Laser

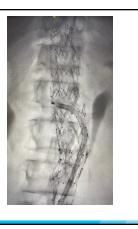

Diagnostic Angiogram confirming within endoleak





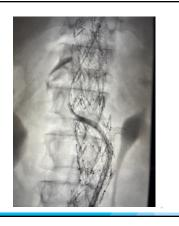

Deployment of the Shape Memory Plug



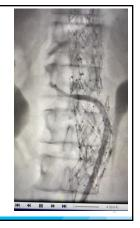

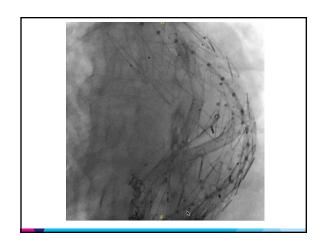

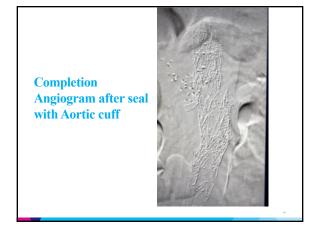

Completion and Follow up

- ▶ Patient tolerated procedure well
- ► AAA nontender and no pulsation
- ► CTA AAA sac reduction

Thank You