



Disclosures • None

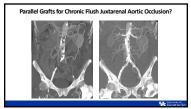



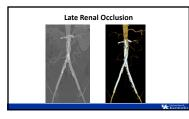

11/20/24

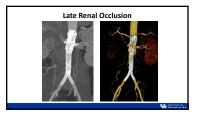



Lysis And Covered Endovascular **Reconstruction of the Aortic** Bifurcation

W





Chronic Aortic Occlusion

Kentucky

- 54 yo male presents to OSH with longstanding claudication and pancreatitis.
- Remote h/o bilateral iliac stents
 CTA shows juxtarenal occlusion.

- Seen as outpatient referral 5 months later, now with gangrene of left foot and ischemic ulcer of right calf.
 Lysis performed 6 months after initial CT scan.



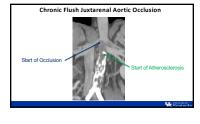

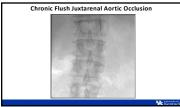

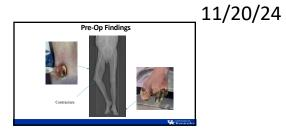

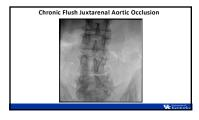

3



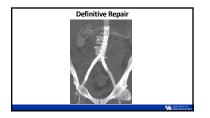



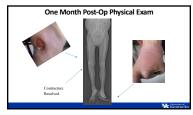

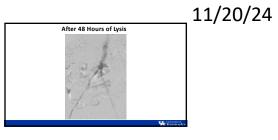

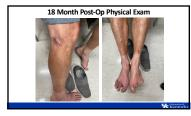



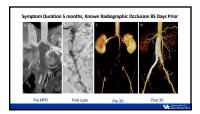

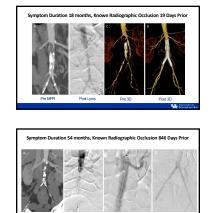

Post CERAB

Post Lysis

Pre MPR

Post CERAB

K Kenti

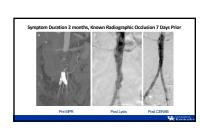

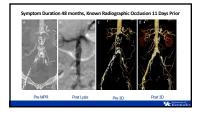

11/20/24

How To Treat Chronic Flush Juxtarenal Aortic Occlusions Endovascularly With Safety • NSQIP 30-Day Mortality -CPT 35646 (ABF Bypass) = 5.2% -CPT 37221 (lilac Stent) = 1.6% Endo Is The Way To Go!

W.

How To Treat Chronic Flush Juxtarenal Aortic Occlusions Endovascularly With Safety

WK

