















































































































Case Presentation •76 year old with angulated juxtarenal AAA and short main right renal artery VIC School of Medicine CARLION CLINIC

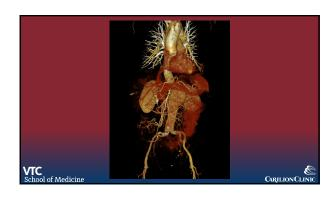

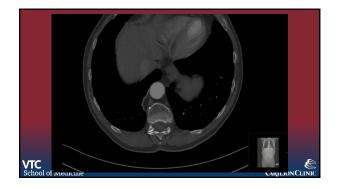





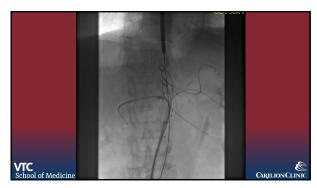



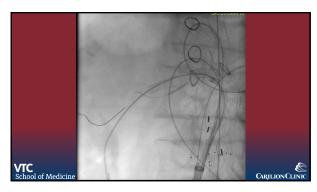

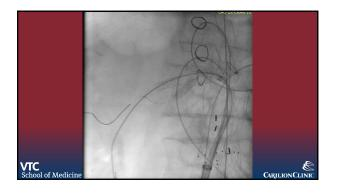

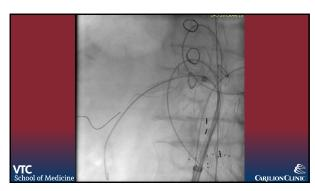





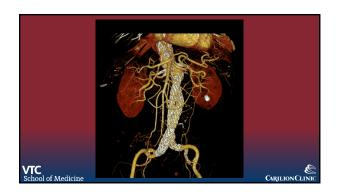

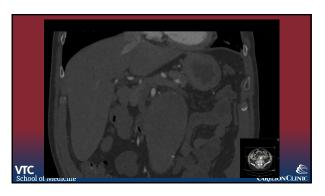

		vs TREO	
	ZFEN	Treo	P-value
Device details (%)	203 (63.2%)	118 (36.8%)	
All cause mortality (%)	54 (29.0%)	15 (13.0%)	0.0012
Average Maximum Aortic Diameter (mm)	61.95	61.77	0.91
Total Modification Time (min)	80.61	71.24	0.01
Total Procedure Time (min)	260.46	207.54	0.00005
Average Number of Fenestrations	3.66	3.24	0.0003



